Diagnostic value of ultrasound in calcium pyrophosphate deposition disease: a systematic review and meta-analysis

Etienne Gamon, Bernard Combe, Thomas Barnetche, Gaël Mouterde

▶ **To cite this version:**

HAL Id: hal-01901082

https://hal.umontpellier.fr/hal-01901082v1

Submitted on 31 May 2021

RMD Open

Rheumatic & Musculoskeletal Diseases

REVIEW

Diagnostic value of ultrasound in calcium pyrophosphate deposition disease: a systematic review and meta-analysis

Etienne Gamon,[1] Bernard Combe,[1] Thomas Barnetche,[2] Gaël Mouterde[1]

ABSTRACT

Objective: A systematic review and meta-analysis of data from cohort studies to analyse the diagnostic performances (ie, sensitivity and specificity) of ultrasound (US) for diagnosis of calcium pyrophosphate deposition (CPPD) disease with microscopic crystal detection used as a gold standard.

Methods: We performed a systematic review of articles published up to December 2014 using EMBASE, MEDLINE and Cochrane databases and abstracts from the past two EULAR and ACR annual meetings. Only studies reporting the performance of US for diagnosis of CPPD disease were selected. A meta-analysis involved the inverse variance method to evaluate global sensitivity and specificity of US. Statistical heterogeneity was assessed by the Cochran Q-test and I^2 values.

Results: The search resulted in 85 articles and 11 abstracts; 17 and 4, respectively, were selected for the systematic review. A total of 262 patients with CPPD disease and 335 controls from 4 original articles and 4 abstracts were included in the meta-analysis. The US diagnostic patterns most frequently recorded were thin hyperechoic bands in the hyaline cartilage (8 articles); hyperechoic spots in fibrous cartilage or in tendons (7 articles); and homogeneous hyperechoic nodules localised in bursa or articular recesses (4 articles). The meta-analysis revealed a heterogeneity of the data, with a sensitivity of 87.9% (95% CI 80.9% to 94.9%) and specificity of 91.5% (95% CI 85.5% to 97.5%) using a random model.

Conclusions: This meta-analysis confirmed that US has high sensitivity and specificity for the diagnosis of CPPD and may be a promising tool for the diagnosis and management of CPPD.

Key messages

What is already known about this subject?
Ultrasound has a high diagnostic performance for CPPD.

What does this study add?
This study pooled all original articles and abstracts currently available to accurately evaluate this diagnostic performance.

How might this impact on clinical practice?
The results might encourage rheumatologists to incorporate ultrasound in the diagnostic process of CPPD.

[1]Rheumatology Department, Lapeyronie Hospital and & EA 2415, Montpellier, France
[2]Rheumatology Department, Pellegrin Hospital, Bordeaux, France

Correspondence to
Dr Gaël Mouterde; g-mouterde@chu-montpellier.fr

INTRODUCTION

Calcium pyrophosphate deposition (CPPD) disease is one of the two main crystal-related arthropathies associated with gout and one of the most common inflammatory joint diseases.[1] It involves the formation of chronic or acute calcium pyrophosphate crystals in joints, fibrous cartilage, tendons or bursa/recesses. Recognised risk factors are ageing, osteoarthritis (OA), previous joint trauma/injury, metabolic disease (haemochromatosis, hyperparathyroidism, hypomagnesaemia) and familial predisposition.[1] The clinical presentation can vary, from asymptomatic to chronic or acute arthritis, frequently associated with OA. Since both acute and chronic CPPD disease can mimic with other severe arthritis such as septic arthritis and rheumatoid arthritis (RA), a precise diagnostic is of capital importance.

CPPD is definitively diagnosed by microscopy identification of characteristic calcium pyrophosphate crystals and was retained in the McCarty criteria for diagnosis of CPPD.[2] However, synovial fluid aspiration or synovial biopsy is sometimes difficult to perform, especially with small joints. Therefore, assessment of imaging techniques to diagnose CPPD can be useful. Although X-rays remain widely prescribed by rheumatologists, they are not of great diagnostic value.[3]

eular 1

Ultrasound (US) has been widely used in daily rheumatology practice for more than 10 years and was recently evaluated in CPPD.[4] However, the role of US in the diagnostic and management of CPPD is not well established. The European League Against Rheumatism (EULAR) CPPD task force recommended routine use of US for CPPD diagnosis, and the sensitivity and specificity seemed excellent and possibly better than those of conventional X-rays.[5]

This study aimed therefore to review the published literature for evidence for US as a diagnostic tool in CPPD, with a focus on validity, reproducibility and feasibility.

METHODS
Search method
We performed a systematic review of English articles published up to 31 December 2014 in MEDLINE (via PubMed), EMBASE and Cochrane databases and in the abstracts accepted in the 2013 and 2014 EULAR and American College of Rheumatology annual meetings. Keywords included 'chondrocalcinosis', 'calcium pyrophosphate', 'calcium pyrophosphate deposition', 'calcium pyrophosphate dihydrate crystal deposition disease', 'ultrasonography', 'ultrasonography Doppler', 'ultrasound imaging', 'ultrasonography interventional' (additional details of the keywords used are in online supplementary figure S1). Studies were included in the systematic review if they used US to scan patients with CPPD and if CPPD was diagnosed by fulfilling the McCarthy criteria or by crystal microscopy or X-rays. We excluded case reports, concise reports, review articles and letters to the editor that were purely commentary or non-human studies. We first screened abstracts and then chose relevant full-text articles. The reference lists of selected articles were manually searched to identify additional relevant reports.

Data extraction
Articles were reviewed independently by two investigators (EG and GM). Then the following information was extracted by use of a predefined data collection form: number of participants, patient characteristics, control group characteristics, follow-up duration, evaluation criteria and main findings. The following methodological features were collected: diagnostic values, US patterns observed, US methodology, comparison with other imaging techniques and reliability. Methodological quality was assessed by the QUADAS tool.[6] Disagreements in quality assessment were resolved by consensus by the two investigators. We attempted to contact authors for missing data.

Statistical analysis
All diagnostic studies with microscopy crystal identification as the gold standard were included in the meta-analysis. The diagnosis had to be at the patient level. The primary criteria were the sensitivity (Se) and specificity (Sp) of US for diagnosis of CPPD. These quantitative assessments were estimated for each study included in the meta-analysis. Statistical heterogeneity among selected studies was tested by the Q-test (χ^2), with a significance level of 0.05, and reported with the I^2 statistic, with high values indicating high heterogeneity. If heterogeneity was rejected, all meta-analysis involved the inverse variance approach (fixed effects model); otherwise, the inverse variance corrected by the inter-study variability was used (random effects model). This method was not relevant for our question because of 100% values for specificity and/or sensitivity. In this case, a correction λ was introduced in the variance calculation: $\dfrac{(\text{count} + \lambda)(n - \text{count} + \lambda)}{(n + 2\lambda)^3}$ which allowed for a common weighted Se/Sp estimation with a 95% CI taking into account the weight of different samples. Se/Sp and 95% CIs are shown by forest plots. All computations were performed using R software (R version 2.12.2 (2012-10-26) with the package meta and the function metaprop. The p value <0.05 was considered statistically significant.

RESULTS
We identified 85 articles in PubMed or EMBASE and 11 abstracts from the past two rheumatology meetings (figure 1); 17 reports of original articles and 4 abstracts were included in the systematic review (9 descriptive studies,[5–14] 12 diagnostic studies[15–26]) (table 1). The meta-analysis involved four original articles[15–17 20] and four abstracts.[23–26] Table 2 provides information on the body region imaged, type of probe and Doppler specification. The pathological patterns studied by US included hyaline cartilage, fibrous cartilage or tendons, and bursa or articular recesses (table 3). Only four reports (19%) described the reproducibility of the imaging technique.

Diagnostic values and meta-analysis
Among the 12 diagnostic studies[15–26] (8 original articles and 4 abstracts), all but one[19] used microscopy observation as the gold standard; 9 of 11 used microscopy crystal identification and 2 of 11 used the McCarthy criteria that included microscopy identification.[2] Among the 11 studies, 9 used arthrocentesis[15–18 20–21 23–24 26] and 2 meniscal operating pieces.[22 25] The articular sites studied were mostly knees (10 articles) as well as elbows (1 article), shoulders (1 article), wrists (2 articles) and feet (2 articles). The age of patients ranged from 49 to 74 years, and the proportion of males ranged from 29% to 71%. The mean disease duration was described in four studies and ranged from 3.9 to 7.2 years. As previously described,[7] the US patterns evaluated were thin hyperechoic bands in the hyaline cartilage (9 articles); hyperechoic spots in fibrous cartilage or in tendons (11 articles) and homogeneous hyperechoic nodules localised in bursa or articular recesses (4 articles). The
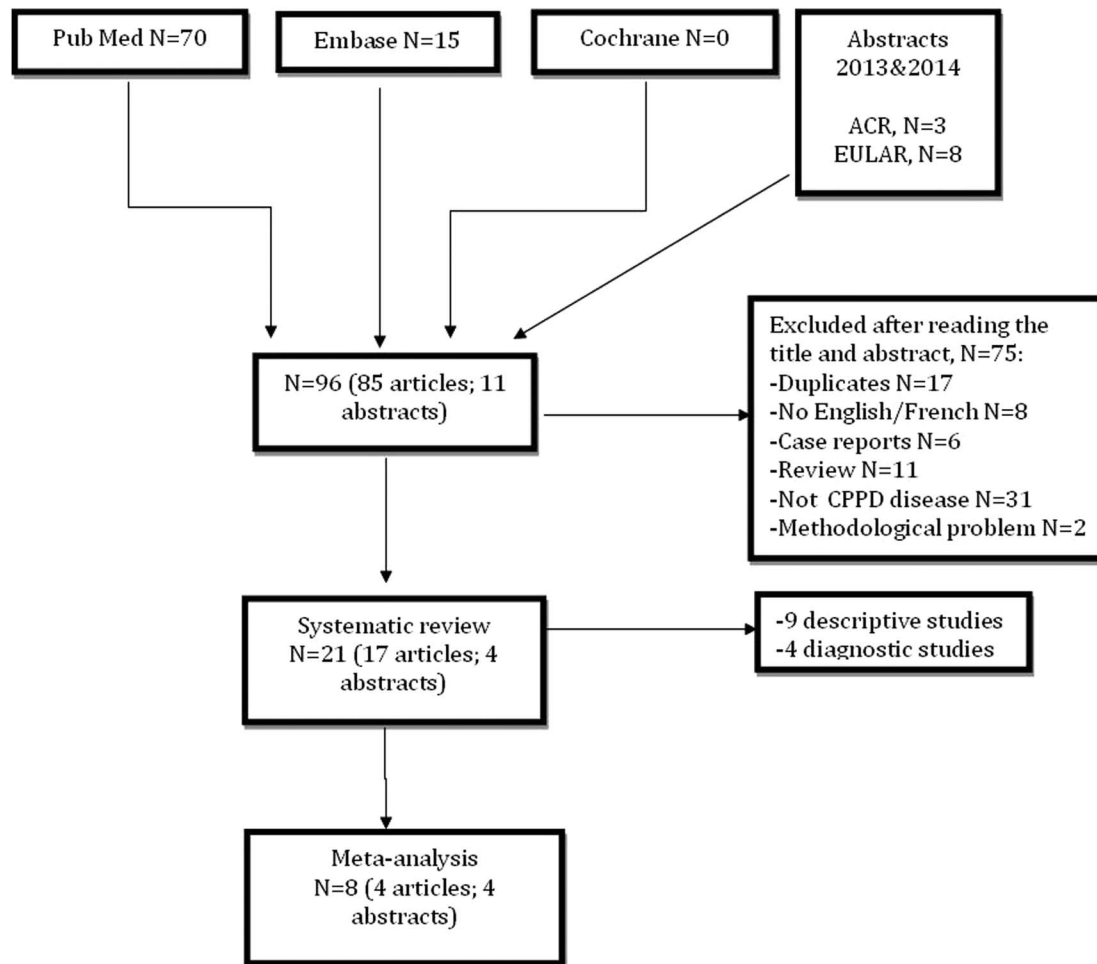
Figure 1 Flow chart of the selection of the articles (CPPD, calcium pyrophosphate deposition).

sensitivity ranged from 15.8%[18] to 100%[24] and specificity from 38.9%[23] to 100%.[17] One study compared US with synovial fluid analysis (with meniscal biopsy as a gold standard).[25] Six studies compared X-ray and US.[17–18 20–21 24 26] One study compared in the same patients the diagnostic values of different patterns.[20]

For the 12 diagnostic studies, 4 were excluded from the meta-analysis: 1 used X-ray as the gold standard,[19] 2 focused on the periarticular structure (plantar fascia and Achilles tendon)[18 21] but used another joint (the knee) as the gold standard for the diagnosis, and 1 was not designed at the patient level.[22] The meta-analysis, based on 262 patients and 335 controls, with a fixed effects model revealed a sensitivity of 91% (95% CI 87.6 to 94.4%, I^2=72.4%) and specificity of 96.6% (95% CI 94.7 to 98.4%, I^2=87.24%) (figure 2) and, with a random effects model, 87.9% (95% CI 80.9 to 94.9%) and 91.5% (95% CI 85.5 to 97.5%), respectively.

Patterns observed
Hyaline cartilage
Table 3 provides details of diagnostic studies focusing on hyaline cartilage. The number of descriptive and diagnostic studies found were equal (n=9 each). CPDD was

described as thin intrahyaline hyperechoic bands parallel to the surface of the cartilage, with monosodium urate deposition observed on the cartilage surface. Calcifications within the cartilage usually do not have a posterior shadow because linear CPPD crystal deposits do not have sufficient compactness to stop the US beam progression. The range of possible expression ranged from isolated hyperchoic spots to extended deposits, which might involve a wide portion of the hyaline cartilage. This pattern was described mainly in the femoral hyaline cartilage of the knee. The prevalence of intrahyaline calcifications in two studies ranged from 0%[17] for the wrist to 30.7%[16] for the knee; the sensitivity of this pattern for diagnosis ranged from 59.5%[20] to 68.7%[15] and specificity from 96.4%[20] to 97.6%[15] (table 3). Nevertheless, a recent study[8] described the correlation of in vivo presence of CPPD on the cartilage surface and a hyperechogenic line by US that could be mistaken for urate deposit and lead to false-negative results.

Fibrous cartilage or tendons
Table 3 provides details of diagnostic studies focusing on fibrous cartilages or tendons in CPPD. Most of the studies found involved diagnosis (n=11) and fewer

Table 1 Systematic review of 21 studies of ultrasonography for diagnosis of CPPD

Study	Diagnosis of CPPD	CPPD cohort size/ comparator cohort size	Primary disease studied	Design	QUADAS scale (/14)	Assessment comparator (imaging or other)
Foldes [19]	X-rays (Resnick)	21/19	CPPD/OA	P, C	8.5	X-ray
Filippucci et al [15]	McCarty criteria	48/84	CPPD/ORD	P, C	12.5	ND
Filippou et al [16]	CPPD synovial crystals	15/28	CPPD/OA	P, C	12.5	ND
Ellabban et al [17]	CPPD synovial crystals	38/22	CPPD/gout and HA	P, C	12.5	X-ray
Falsetti et al [18]	McCarty criteria	57/100	CPPD/OA+H	P, C	10.5	X-ray, CE
Gutierrez et al [20]	CPPD synovial crystals	74/83	CPPD/ORD	P, C	13	X-ray, CE
Ellabban et al [21]	McCarty criteria	38/22	CPPD/OA	P, C	10.5	X-ray, CE
Filippou et al [22]	CPPD meniscal crystals	3/3	CPPD/OA	P, C	10	Histology
Frediani et al [7]	CPPD synovial crystals	11/13	CPPD/OA	P, D	11	X-ray
Contant et al [23]	CPPD synovial crystals	30/36	CPPD/ORD	P, C	13.5	X-ray
Juge et al [24]	CPPD synovial crystals	16/16	CPPD/ORD	P, C	13	X-ray
Catay et al [26]	CPPD synovial crystals	15/60	CPPD/ORD	P, C	13	X-ray, CE
Filippou et al [8]	CPPD meniscal crystals	3/3	CPPD/OA	P, D	13	Histology
Filippucci et al [9]	McCarty criteria	46/39	CPPD/gout	P, D	11	CE
Filippucci et al [10]	McCarty criteria	70/30	CPPD/gout	P, D	9.5	CE
Coari et al [11]	McCarty criteria	28/46	CPPD/ND	P, D	9.5	X-ray
Filippou et al [12]	CPPD synovial crystals	42/0	CPPD	P, D	11	X-ray
Grassi et al [13]	CPPD synovial crystals	34/26	CPPD/gout	P, D	8.5	ND
Filippou et al [25]	CPPD meniscal crystals	25/16	CPPD/OA	P, C	11.5	Histology
Ciapetti et al [14]	CPPD synovial crystals	42/0	CPPD	P, D	8.5	ND
Barskova et al [5]	McCarty criteria	25/0	CPPD	P, C	11	X-ray, CT scan

C, comparative; CE, clinical examination; CPPD, calcium pyrophosphate deposition; D, descriptive; H, healthy; HA, hydroxyapatite; ND, not defined; OA, osteoarthritis; ORD, other rheumatic disease; P, prospective.

Table 2 Description of imaged region and US techniques for investigating CPPD by study

Study	Region imaged	US image reader blinded	Grey scale	MHz	Doppler
Foldes [19]	Knees	ND	Yes	5–10	Yes
Filippucci et al [15]	Knees	Yes	Yes	6–18	Yes
Filippou et al [16]	Knees	Yes	Yes	7.5–13	Yes
Ellabban et al [17]	Knees, shoulders, elbows, wrists	Yes	Yes	7.5–12	Yes
Falsetti et al [18]	Plantar fascia, Achilles tendon	ND	ND	ND	Yes
Gutierrez et al [20]	Knees	Yes	Yes	5–13	Yes
Ellabban et al [21]	Plantar fascia, Achilles tendon	ND	Yes	ND	Yes
Filippou et al [22]	Knee's meniscus	Yes	Yes	ND	Yes
Frediani et al [7]	Knees	Yes	Yes	7.5–13	Yes
Contant et al [23]	Knees, wrists, feet	Yes	Yes	10–18	Yes
Juge et al [24]	Knees	Yes	Yes	ND	Yes
Catay et al [26]	Knees	Yes	Yes	4–13	Yes
Filippou et al [8]	Knee's meniscus	ND	ND	ND	ND
Filippucci et al [9]	Knees	Yes	Yes	9	Yes
Filippucci et al [10]	Shoulder	ND	Yes	4–14	Yes
Coari et al [11]	Knee	ND	Yes	7.5	Yes
Filippou et al [12]	Knees, metacarpal head (2–5), knees, triangular ligament of carpus, calcaneal entheses	ND	Yes	6–18	Yes
Grassi et al [13]	ND	ND	Yes	ND	Yes
Filippou et al [25]	Knees	Yes	Yes	ND	Yes
Ciapetti et al [14]	ND	ND	Yes	6–18	Yes
Barskova et al [5]	Knee	ND	ND	4–13	Yes

CPPD, calcium pyrophosphate deposition; ND, not defined.

were descriptive studies (n=9). CPDD in these sites was the most frequently reported sonographic feature and was described as a 'punctuate' pattern composed of several thin hyperechoic spots more common in fibrous cartilage and in tendons. These aggregates appeared as hyperechoic rounded or amorphous-shaped areas. Calcification of tendons in CPPD disease is typically linear and extensive and might generate an acoustic shadow. This pattern was described mainly in the knee meniscus. Two articles studied this pattern only in the Achilles tendon and plantar fascia.[18 21] The prevalence of fibrous cartilage calcifications in three studies ranged from 56.3%[17] for the wrist to 100%[16] for the knee; the sensitivity ranged from

57.9%[21] to 90.5%[20] and specificity from 96%[18] to 100%.[21] Sensitivity was lower when considering the plantar fascia and Achilles tendon (15.8% and 57.9%, respectively).

Bursa or articular recesses

Table 3 provides details of diagnostic studies of bursa or articular recess calcification in CPPD. The homogeneous hyperechoic nodular or oval deposits localised in bursa and articular recesses (frequently mobile) were typically uniformly rounded in shape with sharply defined margins and could be easily distinguished from joint debris. This pattern was described in only 4 of 12 diagnostic articles or abstracts. In two studies, the

Table 3 Summary of diagnosis studies detailing US imaging in CPPD separated by type of pattern

Type of pattern studied	Study	Prevalence of pattern by site	Sensitivity	Specificity
Hyaline cartilage	Ellabban et al [17]	Knee 28.1%, wrist 0%	ND	ND
	Filippou et al [16]	Knee 30.7%	ND	ND
	Filippucci et al [15]	ND	Knee 68.7%	Knee 97.6%
	Gutierrez et al [20]	ND	Knee 59.5%	Knee 96.4%
Fibrous cartilage and tendons	Ellabban et al [17]	Wrist 56.25%, knee 100%	ND	ND
	Filippou et al [16]	Knee 100%	ND	ND
	Falsetti et al [18]	ND	AT 57.9%, PF 15.8%	AT 100%, PF 96%
	Ellabban et al [21]	ND	AT 57.9%, PF 15.8%	AT 100%, PF 100%
	Gutierrez et al [20]	ND	Knee 90.5%	Knee 97.5%
Bursa/articular recesses	Filippou et al [16]	Knee 23.7%	ND	ND
	Foldes et al [19]	Knee 29.41%	ND	ND

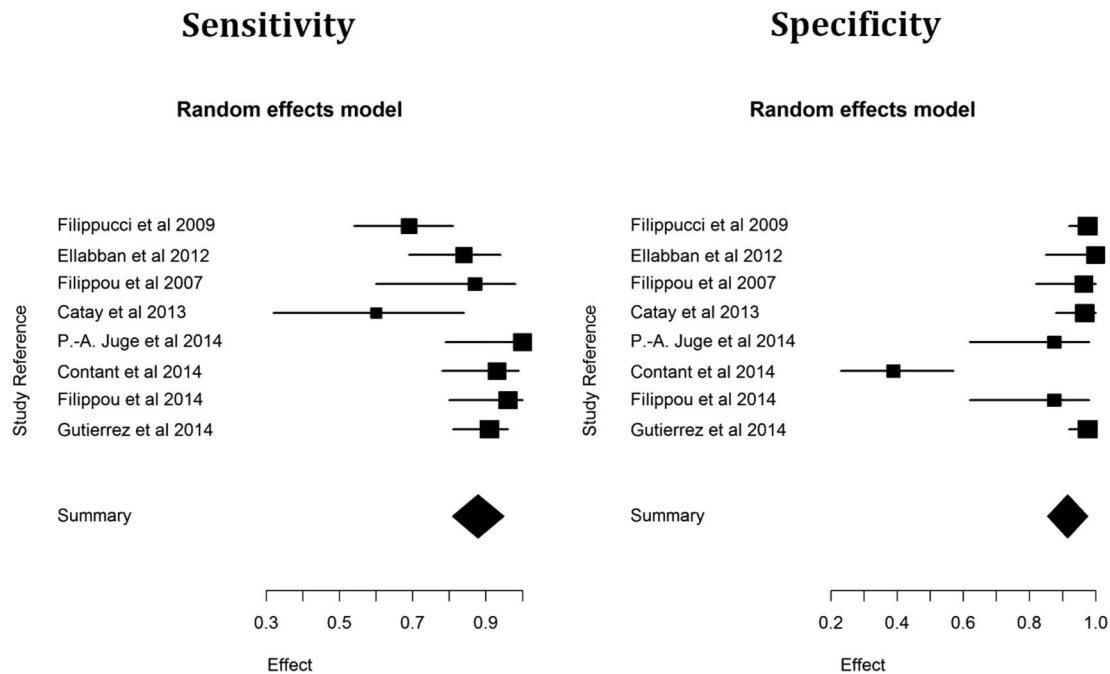CPPD, calcium pyrophosphate deposition; AT, Achilles tendon; ND, not defined; PF, plantar fascia.

Figure 2 Sensitivity and specificity of cohort studies of ultrasonography used for investigating calcium pyrophosphate deposition disease included in the meta-analysis.

prevalence of this pattern ranged from 23.7%[16] to 29.4%[19] in both knees.

Comparison with other imaging techniques

Seven studies[5 17–18 20–21 24 26] compared X-ray and US (table 4). The sensitivity was at least as equal as with X-ray and the δ difference ranged from 0%[18] to 71%[17] in favour of US in those seven studies. Regarding specificity, the values were mainly equal,[17–18 21] slightly inferior in one study,[20] and superior in three others.[5 24 26] One study[5] compared US, X-ray and CT in a cohort of patients with CPPD, without controls, and found that US was the most powerful imaging technique to diagnose CPPD, with a strong sensitivity of 100%.

Site distribution and extent of CPPD deposits

Only one study deals with the extent and site distributions.[12] Filippou *et al*[12] proposed a semiquantitative score (0–3) for the extent of CPPD deposits in each examined site and investigated the number of joints affected in

CPPD. The mean involvement was 4.7 sites per patient and the knee was the most affected site, followed by the wrist, the Achilles tendon and metacarpophalangeal joints (at least one site affected in 41, 37, 23 and 4 of 42 patients, respectively). The highest mean values of the score were for the menisci, followed by the hyaline cartilage of femoral condyles and the calcaneal entheses.

Reliability

Four studies[12 15 20 24] evaluated interobserver reliability, assessed by rereading stored global images. In two studies, the experience of the two ultrasonographers differed.[15 20] Interobserver reliability was moderate to good: κ values for hyaline cartilage ranged from 0.55[15] to 0.81[24] and for fibrous cartilage from 0.68[20] to 1.0.[12] Reproducibility was evaluated in three studies[15 20 24] and ranged from 87%[24] to 91.4%.[20]

Responsiveness

None of the analysed papers dealt with responsiveness.

Table 4 Studies comparing US with other imaging techniques

Study	Ultrasonography		X-rays		CT	
	Sensitivity (%)	Specificity (%)	Sensitivity (%)	Specificity (%)	Sensitivity	Specificity
Gutierrez *et al*[20]	90.5	97.5	83.8	98.8	None	None
Ellabban *et al*[17]	84.2	100	13.2	100	None	None
Catay *et al*[26]	60	96.67	40	83.3	None	None
Falsetti *et al*[18]	57.9	100	52.6	100	None	None
Ellabban *et al*[21]	57.9	100	0	100	None	None
Barskova *et al*[5]	100	ND	52	None	72%	None
Juge *et al*[24]	100	87.5	56	100	None	None
ND, not defined.						

DISCUSSION

Our report is the first systematic review with meta-analysis to examine diagnostic performances of US in CPPD. Although its incidence and prevalence remain unclear, CPPD is a frequent disease with currently no real pharmacological option to address the crystal formation and dissolution.[27] Since the clinical presentation of CPPD can vary and can mimic other rheumatic diseases, its detection relies on the accuracy of the imaging technique used. US has growing importance in the field of rheumatology and specifically in crystal-related arthropathies. After an exhaustive search of the scientific literature, we found several studies of the diagnostic value of US in CPPD, but they included a small number of patients and controls. The meta-analysis allowed us to pool these studies and improve the power.

CPPD patterns are often detected by US, which appears to be valid in detecting hyperechoic bands in hyaline cartilage and hyperechoic spots in fibrous cartilage or in tendons and bursa with histology used as the gold standard. Not surprisingly, the most frequently reported pattern was hyperechoic spots in fibrous cartilage or tendons but with a large range of sensitivity and specificity depending on the examined site. Except for two studies focusing on plantar fascia and Achilles tendon,[18 21] this research alone was very efficient. We have few data on US of bursa. As expected, the sensitivity and specificity obtained with the meta-analysis are very high and confirm that US may be a valid tool to diagnose CPPD. This good performance may result from evaluation of a combination of several patterns and several sites during the same examination. Yet a proper number of joint sites to examine when CPPD is suspected remains to be determined, despite there being no correlation between clinical presentation of CPPD (acute/chronic/asymptomatic) and the number of sites involved.[12]

Unfortunately, few studies compared US with different imaging techniques such as CT scan, MRI or even X-ray for the diagnostics of CPPD disease, but US appears at least as equal as X-ray in specificity and sensitivity. In one study,[5] US even seemed to be the best imaging tool to diagnose CPPD as compared with X-rays or CT.

When reported, the reliability appeared to be moderate to good despite a difference in the experience of sonographers. The responsiveness of US has not been reported, but it is difficult to evaluate because of the lack of specific and efficient treatment. Moreover, it has not been evaluated with other imaging techniques. The power doppler may be useful in detecting the inflammatory activity of CPPD and was frequently used but was never precisely described.

Some limitations should be acknowledged: first, the number of studies of US for CPPD is limited, particularly as compared with US in RA or even gout. The number of patients in the selected studies was often few and the comparators used differed (inflammatory disease, OA, asymptomatic). To evaluate this limitation, we used the QUADAS tool. Overall, the quality of the studies was satisfactory with a QUADAS score varying from 8.5 to 13.5, the base value being 14. None of the studies reported the feasibility of US imaging in CPPD; however, US practicality is considered acceptable relative to other imaging techniques. Since these US lesions are of potential diagnostic utility, defining, standardising and validating US lesions thought to be specific to CPPD are likely to be of clinical benefit, similar to the Outcomes Measures in Rheumatology (OMERACT) US definitions for RA. The biggest issues are still related to the reliability of the technique and the number of joints to scan, since the time required for evaluating multiple joints or lesions can be long. The standardisation of the description of what is considered a US-detected CPPD lesion may better facilitate the development of US as an outcome tool for the diagnosis and monitoring of the disease. Nevertheless, ultrasound is only an indirect approach of the synovial fluid and arthrocentesis should remain the gold standard to rule out septic arthritis and bring out the exact nature of the crystal.[28]

In conclusion, US is a promising tool for the diagnosis and management of CPPD to improve outcomes for patients; however, further work is required, particularly in defining the pathology and establishing the validity and reliability of the US-detected signs.

REFERENCES

1. Zhang W, Doherty M, Bardin T, et al. European League Against Rheumatism recommendations for calcium pyrophosphate deposition. Part I: terminology and diagnosis. *Ann Rheum Dis* 2011;70:563–70.
2. McCarty DJ. Calcium pyrophosphate dihydrate crystal deposition disease: nomenclature and diagnostic criteria. *Ann Intern Med* 1977;87:241–2.
3. Utsinger PD, Resnick D, Zvaifler NJ. Wrist arthropathy in calcium pyrophosphate dihydrate deposition disease. *Arthritis Rheum* 1975;18:485–91.
4. Dufauret-Lombard C, Vergne-Salle P, Simon A, et al. Ultrasonography in chondrocalcinosis. *Jt Bone Spine Rev Rhum* 2010;77:218–21.
5. Barskova VG, Kudaeva FM, Bozhieva LA, et al. Comparison of three imaging techniques in diagnosis of chondrocalcinosis of the knees in calcium pyrophosphate deposition disease. *Rheumatol Oxf Engl* 2013;52:1090–4.
6. Whiting P, Rutjes AW, Reitsma JB, et al. The development of QUADAS: a tool for the quality assessment of studies of diagnostic accuracy included in systematic reviews. *BMC Med Res Methodol* 2003;3:25.
7. Frediani B, Filippou G, Falsetti P, et al. Diagnosis of calcium pyrophosphate dihydrate crystal deposition disease: ultrasonographic criteria proposed. *Ann Rheum Dis* 2005;64:638–40.
8. Filippou G, Adinolfi A, Bozios P, et al. Do not hallow until you are out of the wood! Ultrasonographic detection of CPP crystal deposits in menisci: facts and pitfalls. *ScientificWorldJournal* 2013;2013:181826.

9. Filippucci E, Delle Sedie A, Riente L, et al. Ultrasound imaging for the rheumatologist. XLVII. Ultrasound of the shoulder in patients with gout and calcium pyrophosphate deposition disease. *Clin Exp Rheumatol* 2013;31:659–64.

10. Filippucci E, Scirè CA, Delle Sedie A, et al. Ultrasound imaging for the rheumatologist. XXV. Sonographic assessment of the knee in patients with gout and calcium pyrophosphate deposition disease. *Clin Exp Rheumatol* 2010;28:2–5.

11. Coari G, Iagnocco A, Zoppini A. Chondrocalcinosis: sonographic study of the knee. *Clin Rheumatol* 1995;14:511–14.

12. Filippou G, Filippucci E, Tardella M, et al. Extent and distribution of CPP deposits in patients affected by calcium pyrophosphate dihydrate deposition disease: an ultrasonographic study. *Ann Rheum Dis* 2013;72:1836–9.

13. Grassi W, Meenagh G, Pascual E, et al. "Crystal clear"-sonographic assessment of gout and calcium pyrophosphate deposition disease. *Semin Arthritis Rheum* 2006;36:197–202.

14. Ciapetti A, Filippucci E, Gutierrez M, et al. Calcium pyrophosphate dihydrate crystal deposition disease: sonographic findings. *Clin Rheumatol* 2009;28:271–6.

15. Filippucci E, Riveros MG, Georgescu D, et al. Hyaline cartilage involvement in patients with gout and calcium pyrophosphate deposition disease. An ultrasound study. *Osteoarthr Cartil* 2009;17:178–81.

16. Filippou G, Frediani B, Gallo A, et al. A "new" technique for the diagnosis of chondrocalcinosis of the knee: sensitivity and specificity of high-frequency ultrasonography. *Ann Rheum Dis* 2007;66:1126–8.

17. Ellabban AS, Kamel SR, Omar HASA, et al. Ultrasonographic diagnosis of articular chondrocalcinosis. *Rheumatol Int* 2012;32:3863–8.

18. Falsetti P, Frediani B, Acciai C, et al. Ultrasonographic study of Achilles tendon and plantar fascia in chondrocalcinosis. *J Rheumatol* 2004;31:2242–50.

19. Foldes K. Knee chondrocalcinosis: an ultrasonographic study of the hyalin cartilage. *Clin Imaging* 2002;26:194–6.

20. Gutierrez M, Di Geso L, Salaffi F, et al. Ultrasound detection of cartilage calcification at knee level in calcium pyrophosphate deposition disease. *Arthritis Care Res* 2014;66:69–73.

21. Ellabban AS, Kamel SR, Abo Omar HA, et al. Ultrasonographic findings of Achilles tendon and plantar fascia in patients with calcium pyrophosphate deposition disease. *Clin Rheumatol* 2012;31:697–704.

22. Filippou G, Bozios P, Gambera D, et al. Ultrasound detection of calcium pyrophosphate dihydrate crystal deposits in menisci: a pilot in vivo and ex vivo study. *Ann Rheum Dis* 2012;71:1426–7.

23. Contant E, Ornetti S, Bohm A, et al. Interest of musculoskeletal ultrasound in the diagnosis of calcium pyrophosphate dihydrate deposition disease. *Ann Rheum Dis* 2014;73(Suppl 2):775.

24. Juge P, Ottaviani S, Aubrun A, et al. Sensitivity and reproducibility of ultrasonography in calcium pyrophosphate crystal deposition: a case control study. *Ann Rheum Dis* 2014;73(Suppl 2):784–5.

25. Filippou G, Adinolfi A, Lorenzini S, et al. Ultrasound versus X-rays versus synovial fluid analysis for the diagnosis of calcium pyrophosphate dihydrate deposition disease: is it CPPD [abstract]? *Arthritis Rheum* 2014;66(Suppl 11):184.

26. Catay E, Ruta S, Rosa J, et al. Knee effusion: sensitivity and specificity of ultrasound for the identification of calcium pyrophosphate crystals [abstract]. *Arthritis Rheum* 2013;65(Suppl 10):859.

27. Zhang W, Doherty M, Pascual E, et al. EULAR recommendations for calcium pyrophosphate deposition. Part II: management. *Ann Rheum Dis* 2011;70:571–5.

28. Oliviero F, Scannu A, Punzi L, et al. Prevalence of calcium pyrophosphate and monosodium urate crystals in synovial fluid of patients with previously diagnosed joint disease. *Jt Bone Spine Rev Rhum* 2013;80:287–90.